Journal of Nephropathology

CrossMark

Infant onset systemic lupus erythematosus presenting as nephrotic syndrome

Pouneh Dokouhaki¹, Assel Rakhmetova^{1,2*}, Abdullah Alabbas³

¹Department of Laboratory Medicine and Pathology, University of Alberta, Edmonton, Canada ²Research Fellow, International Society of Nephrology, Brussels, Belgium

³Department of Pediatrics, Division of Nephrology, University of Alberta, Edmonton, Canada

ARTICLE INFO	ABSTRACT
<i>Article type:</i> Case Report	Background: Membranous nephropathy (MGN) is one of the most common glomerular disease seen among adults. However, it is a rare histological presentation in pediatric
Article history: Received: 14 June 2017 Accepted: 19 October 2017 Published online: 17 December 2017 DOI: 10.15171/jnp.2018.08	population. In contrast to MGN in adults where primary form is known to be the leading subtype of the disease, secondary cause is more prevailing in children. <i>Case Presentation:</i> We describe a case of an infant presenting with nephrotic syndrome (NS) and negative serology work-up. Kidney biopsy showed the picture of severe diffuse MGN confirmed by light, immunofluorescence and electron microscopy studies. "Full-house"
<i>Keywords:</i> Nephrotic syndrome Membranous glomerulonephritis Lupus nephritis Membranous nephropathy	pattern by immunofluorescence, numerous well-demarcated sub-epithelial deposits and tubuloreticular inclusions strongly suggested type V lupus nephritis. <i>Conclusions:</i> NS due to MGN is rarely seen in infancy. Secondary causes such as autoimmune disease or systemic infection need to be considered for appropriate management.

Implication for health policy/practice/research/medical education:

Membranous glomerulonephritis is uncommon in children and in contrast to adults, is commonly due to secondary causes. Therefore, extensive investigations in children with membranous nephropathy (MGN) is necessary to rule out the underlying disorders, such as systemic lupus erythematosus or infections.

Please cite this paper as: Dokouhaki P, Rakhmetova A, Alabbas A. Infant onset systemic lupus erythematosus presenting as nephrotic syndrome. J Nephropathol. 2018;7(1):22-24. DOI: 10.15171/jnp.2018.08.

1. Introduction

Membranous glomerulonephritis (MGN) is characterized by a progressive renal disease with nephrotic syndrome (NS). It rarely affects pediatric population, and is particularly uncommon in infants. MGN is known to be due to a secondary cause in this population. The clinical picture of MGN in children varies from sub-nephrotic proteinuria to classic NS that can occur with hematuria (1). Kidney biopsy is the golden standard for establishing the morphological diagnosis. Pathomorphological presentation is characterized by formation of epimembranous deposits along glomerular basement membranes. However, the histological features are shared between primary and secondary MGN. As illustrated in the case presented here, we recommend full clinical assessment of infants presenting with MGN to rule out the secondary causes.

2. Case Presentation

A 2-month old girl presented to the emergency room with 2 day history of melena and bruises. Her physical examination was significant for edema and generalized petechiae and ecchymosis. The mother's obstetric and past medical history were unremarkable.

Laboratory tests revealed a coombs-positive normochromic anemia, thrombocytopenia, low serum complement levels (C3/C4/CH50), normal renal function with nephrotic-range proteinuria and

^{*}Corresponding author: Assel Rakhmetova, Email: rakhmeto@ualberta.ca

microscopic hematuria. She received intravenous immunoglobulin (IVIg) and IV methylprednisolone with partial response. Her urine protein/creatinine was 14076 mg/g, serum albumin and protein were 1.5 g/dL and 3.6 g/dL respectively. Serum creatinine and blood pressure were normal. All serological tests including ANA and anti-dsDNA were negative, in both the patient and her mother.

Renal biopsy showed diffuse proliferative glomerulonephritis (PGN) with marked mesangial and endocapillary hypercellularity. Glomerular basement membranes were thickened with silver-positive epimembranous spike-like extension (Figure 1a-d). Immunofluorescence showed "full-house" pattern. Electron microscopy revealed sub-epithelial deposits consistent with MGN. Many tubuloreticular inclusions were identified (Figure 2a-c). Accordingly, cyclosporine was added to oral prednisone resulting in complete remission of NS within few weeks.

3. Discussion

MGN is rare in young children (2). Unlike adults, MGN in children occurs most frequently secondary to systemic infections or autoimmunity (3). Our case presented with steroid resistant NS and her kidney biopsy unequivocally demonstrated characteristic immune-complex deposits of MGN in the context of a PGN with features of lupus nephritis. This morphologic picture strongly suggests the diagnosis of type V lupus nephritis (according to ISN/ RPS 2004 lupus nephropathy classification). However, patient's age, clinical picture and persistently negative serology raises the differential diagnosis of a monogenic SLE or lupus-like phenotype caused by mutations in the genes involved in complement pathway (C1q), intracellular signaling (PKC-\delta) and apoptosis regulation (Fas-L) (4). Further work-up and molecular testing is underway at this time.

4. Conclusions

Systemic lupus erythematosus (SLE) class V presenting as overt NS is rare in infants and it raises the concern for underlying etiologies. Complete clinical assessment and laboratory investigation for immune dysregulation syndromes such Juvenile SLE or type 1 interferonopathy need to be considered in such as cases.

Acknowledgments

This work has been done through A.R. funded fellowship.

Authors' contribution

All authors passed all criteria for authorship contribution based on recommendations of the International Committee of Medical Journal Editors. PD and AR

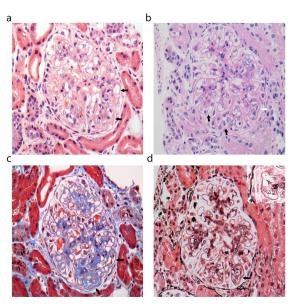

Figure 1. Light microscopy of a representative glomerulus (×400). (a) H&E stain; black arrows show rigid capillary loops with thickened glomerular basement membrane (GBM). (b) PAS stain; black arrows show diffuse endocapillary proliferation and white arrow shows PAS positive deposit along GBM. (c) Trichrome stain highlights fuchsinophilic deposits along GBM. (d) Silver stain; black arrow and the inset picture (×600) show argyrophilic GBM "spikes".

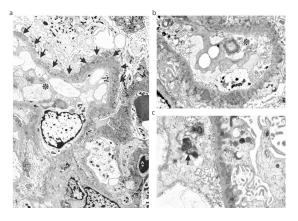

Figure 2. Representative electron micrographs of a glomerulus: (a) capillary loop (marked by arrows) with diffuse numerous subepithelial electron dense well demarcated immune-type deposits. (*) marks the lumen of the glomerular capillary (×1500). (b) Higher magnification of the capillary loop and the deposits (×2000). (c) Subepithelial deposits (*) and tubuloreticular inclusions inside the endothelial cell cytoplasm (\rightarrow) (×2500).

handled the case and prepared the manuscript. AA supervised the clinical workup. PD prepared the primary draft. Abdullah Alabbas edited and finalized the manuscript. All authors read and signed the final paper.

Ethical considerations

Ethical issues (including plagiarism, data fabrication,

Dokouhaki P et al

double publication) have been completely observed by the authors.

Conflicts of interests

The authors declared no potential conflicts of interest with respect to the case, authorship, and/or publication of this article.

Funding/Support

None.

References

- Menon S, Valentini RP. Membranous nephropathy in children: clinical presentation and therapeutic approach. Pediatr Nephrol. 2010;25(8):1419-28. doi: 10.1007/s00467-009-1324-5.
- Ayalon R, Beck LH Jr. Membranous nephropathy: not just a disease for adults. Pediatr Nephrol. 2015;30(1):31-9. doi: 10.1007/s00467-013-2717-z.
- 3. Rheault MN. Nephrotic and nephritic syndrome in the newborn. Clin Perinatol. 2014; 41(3):605-18.
- Lo MS. Monogenic Lupus. Curr Rheumatol Rep. 2016; 18(12):71. doi: 10.1007/s11926-016-0621-9.

Copyright © 2018 The Author(s); Published by Society of Diabetic Nephropathy Prevention. This is an open-access article distributed under the terms of the Creative Commons Attribution License (http://creativecommons.org/licenses/by/4.0), which permits unrestricted use, distribution, and reproduction in any medium, provided the original work is properly cited.